9

Research Article

Operative management of acute cholecystitis in pregnancy: Case report

Lora Varbanova¹, Konstantin Ivanov Kostov¹, Mariya Sevdalinova Chaneva², Stefka Achkova Ivanova³, Petar Yordanov Atanasov², Venceslava Atanasova⁴

1 Department of General, Visceral and Emergency Surgery, UMHATEM "N. I. Pirogov", Sofia, Bulgaria

2 Clinic of Internal Diseases, University Multidisciplinary Hospital for Active Treatment and Emergency Medicine "N. I. Pirogov", Sofia, Bulgaria

3 Bulgarian Pharmaceutical Science Society, Sofia, Bulgaria

4 Bulgarian Pharmaceutical Union, Sofia, Bulgaria

Corresponding author: Stefka Achkova Ivanova (ivanovastefka_pharm@yahoo.com)

Received 8 October 2023 • Accepted 11 October 2023 • Published 23 October 2023

Citation: Varbanova L, Kostov KI, Chaneva MS, Ivanova SA, Atanasov PY, Atanasova V (2023) Operative management of acute cholecystitis in pregnancy: Case report. Pharmacia 70(4): 1195–1199. https://doi.org/10.3897/pharmacia.70.e113881

Abstract

Introduction: Acute cholecystitis is the second most common non-obstetric surgical disease during pregnancy. There have been several trials comparing operative and non-operative management in the past.

Purpose: To present a clinical case from our practice and to compare clinical management with worldwide standards.

Materials and methods: A 42-year-old patient in the 20th gestational week presented to our department with complaints of pain in the epigastrium and RUQ, as well as a single incidence of vomiting, during the last two days.

Results: We operated 15 h after admission and did a standard laparoscopy. The patient was discharged on the 4th postoperative day.

Conclusion: A review of the available literature shows the prevalence of early laparoscopic cholecystectomy, while non-operative management has proven to have higher complication rates. Laparoscopic surgery in pregnancy has proven to be safe for both mother and fetus. In our case, the patient was operated on within the first 24 hours of admission. We did not observe any complications during her stay and follow-up.

Keywords

acute cholecystitis, laparoscopic surgery, pregnancy, mini-invasive approach

Introduction

Acute cholecystitis is amongst the most common surgical diseases managed by the general surgeon. It affects between 10–15% of the population (Gilo et al. 2009). Risk factors for the development of cholelithiasis and subsequent cholecystitis include female sex, high BMI, dyslipidemia, as well as race (Knab et al. 2014). Patients with acute

cholecystitis present with pain in the RUQ, nausea, vomiting, and anorexia. On the physical exam, we can conclude the presence of fever, rebound tenderness in the RUQ, and a positive Murphy's symptom. The gold standard for treatment is laparoscopic cholecystectomy (Mendez-Sanchezet et al. 2006).

The formation of biliary stones is potentiated by pregnancy. It has been ascertained that between 10–15% of the

Copyright Varbanova L et al. This is an open access article distributed under the terms of the Creative Commons Attribution License (CC-BY 4.0), which permits unrestricted use, distribution, and reproduction in any medium, provided the original author and source are credited.



The purpose of this case report is to present a case from our clinical practice and compare our management with the latest guidelines.

Materials and methods

The patient is a 42-year-old female G3 P2 in the 20th gestational week. She was brought to the hospital by the emergency services with complaints of pain in the epigastrium and RUQ, as well as a single incidence of vomiting, during the last two days. She was referred to a surgeon after an OBGYN consultation.

At the time of the initial exam, the patient was afebrile and hemodynamically stable. The abdomen is painful upon palpation in the RUQ and epigastrium, with rebound tenderness. She was admitted to the Department of General Surgery for observation.

Initial medical treatment included i.v fluids, spasmolytics, and analgesics. Abdominal ultrasound and laboratory were repeated. Due to the unsatisfactory result of the medical treatment, clinical signs of local peritoneal irritation, and the result of the repeated ultrasound, it was decided to move on to surgical treatment.

Preoperatively, the patient was consulted with an OBGYN, a cardiologist, and an anesthesiologist.

She was positioned on her back, with the operating table rotated to the left.

Table 1.

	42yG3 P2 20 th gest.w.
History	• Pain in RUQ and epigastrium from 2 day
	• Sweating
	Single incidence
	of vomiting
Physical exam	• Afebrile
	• RR 100/60 Fr 85/min
	• Abdomen – painful upon palpation in RUQ
	and epigastrium with rebound tenderness
Current therapy	Nataspin H, Magnerot, Rotaspin, Vit. D, Espumisan

Table 2. Clinical laboratory.

	Upon admission	Repeated labs.	1 POD	2 POD	3 POD
Hbg/l	118	108	110	102	105
Leu ×10 ⁹ /l	12.8	14	13.7	13.6	11.1
CRPmg/dL (0.00-0.05)	-	0.74	-	11.48	-

Table 3. Ultrasound.

	, , , , , , , , , , , , , , , , , , , ,
l in	The first port was inserted above the umbilicus us-
/ in	ing the Hasson technique. The following two ports were
dge	placed under video control – one in the epigastrium and
and	one in the mid-axillary line to the left.

After careful revision of the abdominal cavity, a gangrenous cholecystitis, pericholecystitis and local sero-fibrinous peritonitis wereverified intraoperatively.

Standard laparoscopic cholecystectomy was then performed. One abdominal drain was placed in the subhepatic space.

Postoperatively, the patient was again consulted with OBGYN.

The postoperative medical therapy included i.v fluids, empirical antibiotics treatment (cefoperazone 2×2 g), spasmolytics, analgesics, LMWH and Cormagnesin 800 mg/24 h at a continuous infusion.

During her stay in the clinic, we did not observe any complications. Daily consultations with a cardiologist and an OBGYN. The patient complained of pain and nausea during the first two days. The urethral catheter was removed on the 2nd POD. The abdominal drain was removed on the 3rd POD. The patient was discharged on 4th POD in a satisfactory general condition and referred to an OBGYN for follow-ups.

Discussion

Acute cholecystitis is the second most common non-obstetric surgical condition after appendicitis in pregnant patients. Presence of gallstones has been verified in 30% of the patients. The incidence of symptomatic gallbladder disease is between 0.05% to 0.8%. Acute cholecystitis can be observed in 0.1% of the patients (Gilo et al. 2009). There is no difference in the frequency between pregnant and non-pregnant patients.

When discussing acute cholecystitis during pregnancy, the physiological changes that occur should also be taken into consideration (Mendez-Sanchezet et al. 2006; Diegelmann 2012). The serum levels of progesterone and estrogen are elevated and lead to relaxation of the smooth muscle tissue, including that of the gallbladder (Augustin and Majerović 2007). Its lowered contractility leads to slower or incomplete post-prandial gallbladder emptying, stasis, and retention of sludge (Behar 1999).

Transient changes in the biliary system have been observed that lead to 50% increase in biliary secretion, as well as changes in the composition of the bile. The levels of cholesterol increase, while the percentage of chenodeoxycholic acid decreases. As increase in the aggregation of the cholesterol crystals and the viscosity of the bile has been noted (Mendez-Sanchezet et al. 2006).

Upon admissionControm US3 PODNo pathology
detectedGallblader - 42 mm long, wall 3 mm thick,
no sighns of gallstonesSmall collection of freely moving fluid in the subhepatic space with small hypoechoic
elements in the coaction and distal in the lateral canals with anechoic structure.
No signs of forming of limited liquid collections.

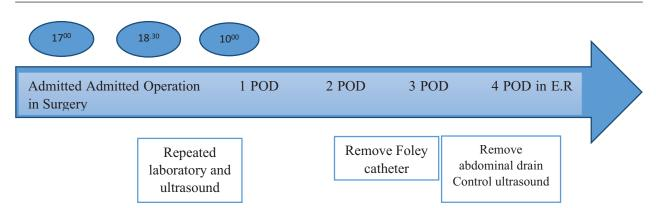

Figure 1. Timeline.

The gravid uterus is considered an abdominal organ from the 12th gestational week onwards. With the progression of the pregnancy, it increases in volume and displaces and compresses the viscera (Diegelmann 2012).

The differential diagnosis for acute cholecystitis should include acute appendicitis, acute pancreatitis, pyelonephritis, HELLP syndrome, acute fatty liver in pregnancy, acute myocardial infarction, preeclampsia, pneumonia, and herpes zoster.

The signs and symptoms of acute cholecystitis on pregnant and non-pregnant patients are similar. However, it should be noted that complaints of nausea, vomiting, and abdominal pain are frequent in the healthy pregnant population. Murphy's symptom is observed with less frequency and is not as characteristic in pregnant patients (Augustin and Majerović 2007). With the progression of the pregnancy the anatomical position of the viscera changes. The abdominal wall is weaker and the signs of peritonitis develop slower. All of that can cause difficulty during the physical examination.

The obstetric examination and the evaluation of the fetal vitality are required. The diagnostics and treatment of these patients should be done by a multidisciplinary team.

CBC, AST, ALT, Alkaline phosphatase, amylase, lipase, and total bilirubin should be checked. Laboratory values such as WBC, Amylase, Alkaline phosphatase total bilirubin are not as indicative, however, due to being elevated during a normal pregnancy (Augustin and Majerović 2007).

Abdominal ultrasound has been shown to have high sensitivity for detecting acute cholecystitis – 85% in pregnant and 95% in non-pregnant patients (Gilo et al. 2009). MRI can also be employed with 77% sensitivity.

There are two main treatment strategies – non-operative (NOM) and operative (OM) management the latter, which includes open (OC) and laparoscopic cholecystectomy (LC).

There has been much debate on the optimal course of action in such cases. According to the

Society of American Gastroenterologists and Endoscopic Surgeons' (SAGES) latest guidelines revised in 2022 "Laparoscopic cholecystectomy is the treatment of choice in the pregnant patient with symptomatic gallbladder disease, regardless of trimester (++; weak)". A consensus that is shared by Ball et al. 2019a "Evidence-Based Guideline on Laparoscopy in Pregnancy Commissioned by the British Society for Gynecological Endoscopy".

Laparoscopic surgery, as a whole, has been proven to have no higher adverse birth outcomes in pregnant patients, compared to those who had not undergone surgery (Ball et al. 2019a, 2019b). The American Society of Anesthesiology 2019 came up with a consensus that stated that there is no evidence that anesthesia has any effect on the fetus in utero (Nonobstetric Surgery During Pregnancy 2019).

Laparoscopic cholecystectomy in pregnancy has been proven to be safe (Rios-Diaz et al. 2020). Historically surgeons and obstetricians advocated for initial NOM and only in the cases it failed – a prompt surgery (Casey and Cox 1996).

In comparing non-operative management (NOM) with operative one (OM), is important to note the specific obstetric complications that may arise – fetal loss, preterm delivery, abortion, amniotic infection, and antepartum haemorrhage (Cosenza et al. 1999) There is no overall difference in mortality rate between non-pregnant and pregnant patients that have underwent LC (Silvestri et al. 2011).

A group compared NOM, OC and LC. They concluded that NOM had a statistically significant higher rate of maternal and fetal complications compered to operative management. And LC had a statistically significant lower rate of surgical, maternal and fetal complication compared to OC (Kuy et al. 2009).

It was concluded that NOM group has a higher rate of complication compared to OM group. A higher rate of recurrent symptoms, frequent E.R. visits and readmissions in patients that underwent NOM, ante and postpartum was reported (Othman et al. 2012; Jorge et al. 2015). Up to 38% of the patients were reported to have had suboptimal outcome in the NOM group (Lu et al. 2004). Another study reported that up to a quarter of the NOM group failed to respond to the treatment and required subsequent surgery (Date et al. 2008). A higher incidence of fetal mortality was ascertained in the NOM group compared (Jelin et al. 2008).

Cheng et al. (2021) did a longer study that reported LC within the first 24 h after admission is connected with lower maternal and fetal complications.

The operative technique is more or less standard, however, there are some technical considerations. There is no concrete consensus on the port placement in the reviewed literature. Most authors show a preference for the Hasson technique compared with Verrsess due to the hypothetical risk of trauma to the uterus. There is no study that proves that, however (Othman et al. 2012). The Veress' needle has been reported to be safe in creating pneumoperitoneum in LUQ (Ball et al. 2019a, 2019b).

The patient should be placed in left lateral position (Ball et al. 2019a, 2019b; SAGES 2022) or the table rotated to the left (Hani 2007) so to avoid compression of the vena cava and the aorta.

Lower pressure between 10–12 mmHg (Balinskaite et al. 2017; Ball et al. 2019a, 2019b) should be used for the pneumoperitoneum. Some authors allow CO_2 pressure up to 15 mm Hg (Upadhyay et al. 2007; SAGES 2022).

Pre- and post-operative monitoring of fetal hear sounds in advised (Ball et al. 2019a, 2019b; SAGES 2022).

The use of fetal monitoring intraoperatively is advised. The use of tocolytics is not shown to reduce contractions and preterm labour (Ball et al. 2019a, 2019b; SAGES 2022).

Intraoperative monitoring of CO_2 so to avoid hypoand hypercapnia that can lead to fetal acidosis. Noninvasive monitoring of $ETCO_2$ has proven enough and there is no need to utilize invasive monitoring of arterial pCO_2 (Ball et al. 2019a, 2019b; SAGES 2022).

Conclusion

Acute cholecystitis is the second most common non-obstetric surgical disease during pregnancy. Clinical diagnosis is complicated due to normal physiological changes that pregnant women undergo. Ultrasound or MRI is required.

While there is no concrete consensus regarding the management of acute cholecystitis, recent publications lean towards early laparoscopic cholecystectomy. Non-operative management has proven to have high complication rates. Laparoscopic surgery has proven to be safe in any trimester of pregnancy with favorable outcomes.

In our case, the patient was operated on 15 h after admission and stayed for 4 days post-op. We did not observe any complications during her stay. Upon discharge, she was referred for followup by her obstetrician.

Acknowledgement

This study did not receive any funding. There is no commercial or propriety interest.

References

- Augustin G, Majerović M (2007) Non-obstetrical acute abdomen during pregnancy. European Journal of Obstetrics and Gynecology and Reproductive Biology 131(1): 4–12. https://doi.org/10.1016/j. ejogrb.2006.07.052
- Ball E, Waters N, Cooper N, Talati C, Mallick R, Rabas S, Mukherjee A, Sri Ranjan Y, Thaha M, Doodia R, Keedwell R, Madhra M, Kuruba N, Malhas R, Gaughan E, Tompsett K, Gibson H, Wright H, Gnanachandran C, Hookaway T, Baker C, Murali K, Jurkovic D, Amso N, Clark J, Thangaratinam S, Chalhoub T, Kaloo P, Saridogan E (2019a) Evidence-based guideline on laparoscopy in pregnancy. Commissioned by the British Society for Gynaecological Endoscopy (BSGE) Endorsed by the Royal College of Obstetricians & Gynaecologists (RCOG). Facts, Views & Vision in ObGyn 11(1): 5–25. [PMID: 31695854; PMCID: PMC6822954]
- Ball E, Waters N, Cooper N, Talati C, Mallick R, Rabas S, Mukherjee A, Sri Ranjan Y, Thaha M, Doodia R, Keedwell R, Madhra M, Kuruba N, Malhas R, Gaughan E, Tompsett K, Gibson H, Wright H, Gnanachandran C, Hookaway T, Baker C, Murali K, Jurkovic D, Amso N, Clark J, Thangaratinam S, Chalhoub T, Kaloo P, Saridogan E (2019b) Erratum: Evidence-Based Guideline on Laparoscopy in Pregnancy. Facts, Views & Vision in ObGyn 11(3): 261–261. [PMCID: PMC7053564]
- Balinskaite V, Bottle A, Sodhi V, Rivers A, Bennett PR, Brett SJ, Aylin P (2017) The risk of adverse pregnancy outcomes following nonobstetric surgery during pregnancy. Annals of Surgery 266(2): 260–266. https://doi.org/10.1097/SLA.000000000001976
- Behar J (1999) Clinical aspects of gallbladder motor function and dysfunction. Current Gastroenterology Reports 1(2): 91–94. https://doi. org/10.1007/s11894-996-0005-9
- Casey BM, Cox S (1996) Cholecystitis in pregnancy. infectious diseases in obstetrics and gynecology. https://doi.org/10.1155/s1064744996000592

- Cheng VC, Matsushima K, Sandhu K, Ashbrook M, Matsuo K, Inaba K, Demetriades D (2021) Surgical trends in the management of acute cholecystitis during pregnancy. Surgical Endoscopy and Other Interventional Techniques 35(10): 5752–5759. https://doi.org/10.1007/ s00464-020-08054-w
- Cosenza CA, Saffari B, Jabbour N, Stain SC, Garry D, Parekh D, Selby RR (1999) Surgical management of biliary gallstone disease during pregnancy. American Journal of Surgery 178(6): 545–548. https:// doi.org/10.1016/s0002-9610(99)00217-2
- Date RS, Kaushal M, Ramesh A (2008) A review of the management of gallstone disease and its complications in pregnancy. American Journal of Surgery 196(4): 599–608. https://doi.org/10.1016/j.amjsurg.2008.01.015
- Diegelmann L (2012) Nonobstetric abdominal pain and surgical emergencies in pregnancy. Emergency Medicine Clinics of North America 30(4): 885901. https://doi.org/10.1016/j.emc.2012.08.012
- Gilo N, Amini D, Landy HJ (2009) Appendicitis and cholecystitis in pregnancy. Clinical Obstetrics and Gynecology 52(4): 586–596. https://doi.org/10.1097/grf.0b013e3181c11d10
- Hani MB (2007) Laparoscopic surgery for symptomatic cholelithiasis during pregnancy. Surgical Laparoscopy, Endoscopy and Percutaneous Techniques 17(6): 482–486. https://doi.org/10.1097/ sle.0b013e3181379e3d
- Jelin EB, Smink DS, Vernon AH, Brooks DJ (2008) Management of biliary tract disease during pregnancy: a decision analysis. Surgical Endoscopy and Other Interventional Techniques 22(1): 54–60. https://doi.org/10.1007/s00464-007-9220-1
- Jorge A, Keswani RN, Veerappan A, Soper NJ, Gawron AJ (2015) Non-operative management of symptomatic cholelithiasis in pregnancy is associated with frequent hospitalizations. Journal of Gastrointestinal Surgery 19(4): 598–603. https://doi.org/10.1007/s11605-015-2757-8

- Knab LM, Boller AM, Mahvi DM (2014) Cholecystitis. Surgical Clinics of North America 94(2): 455–470. https://doi.org/10.1016/j. suc.2014.01.005
- Kuy S, Roman SA, Desai RA, Sosa JA (2009) Outcomes following cholecystectomy in pregnant and nonpregnant women. Surgery 146(2): 358–366. https://doi.org/10.1016/j.surg.2009.03.033
- Lu E, Curet MJ, El-Sayed YY, Kirkwood KS (2004) Medical versus surgical management of biliary tract disease in pregnancy. American Journal of Surgery 188(6): 755–759. https://doi.org/10.1016/j.amjsurg.2004.09.002
- Mendez-Sanchez N, Chavez-Tapia NC, Uribe M (2006) Pregnancy and gallbladder disease. Annales of Hepatology 5(3): 227–230. https://doi.org/10.1016/S1665-2681(19)32018-6 [PMID: 17060890]
- Nonobstetric Surgery During Pregnancy (2019) Nonobstetric Surgery During Pregnancy (n.d.). ACOG. https://www.acog.org/clinical/ clinical-guidance/committeeopinion/articles/2019/04/nonobstetric-surgery-during-pregnancy
- Othman M, Stone EA, Hashimi M, Parasher G (2012) Conservative management of cholelithiasis and its complications in pregnancy is associated with recurrent symptoms and more emergency

department visits. Gastrointestinal Endoscopy 76(3): 564-569. https://doi.org/10.1016/j.gie.2012.04.475

- Rios-Diaz AJ, Oliver EJ, Bevilacqua LA, Metcalfe D, Yeo CJ, Berghella V, Palazzo F (2020) Is it safe to manage acute cholecystitis nonoperatively during pregnancy? Annals of Surgery 272(3): 449–456. https:// doi.org/10.1097/SLA.00000000004210
- SAGES (2022) SAGES Society of American Gastrointestinal and Endoscopic Surgeons. Guidelines for the Use of Laparoscopy during Pregnancy - A SAGES Publication. SAGES. https://www.sages.org/publications/ guidelines/guidelines-for-diagnosis-treatment-and-use-of-laparoscopy-for-surgical-problems-during-pregnancy/
- Silvestri MM, Pettker CM, Brousseau EC, Dick MA, Ciarleglio MM, Erekson EA (2011) Morbidity of appendectomy and cholecystectomy in pregnant and nonpregnant women. Obstetrics and Gynecology 118(6): 1261–1270. https://doi.org/10.1097/AOG.0b013e318234d7bc
- Upadhyay A, Stanten S, Kazantsev G, Horoupian R, Stanten A (2007) Laparoscopic management of a nonobstetric emergency in the third trimester of pregnancy. Surgical Endoscopy and Other Interventional Techniques 21(8): 1344–1348. https://doi.org/10.1007/s00464-006-9104-9